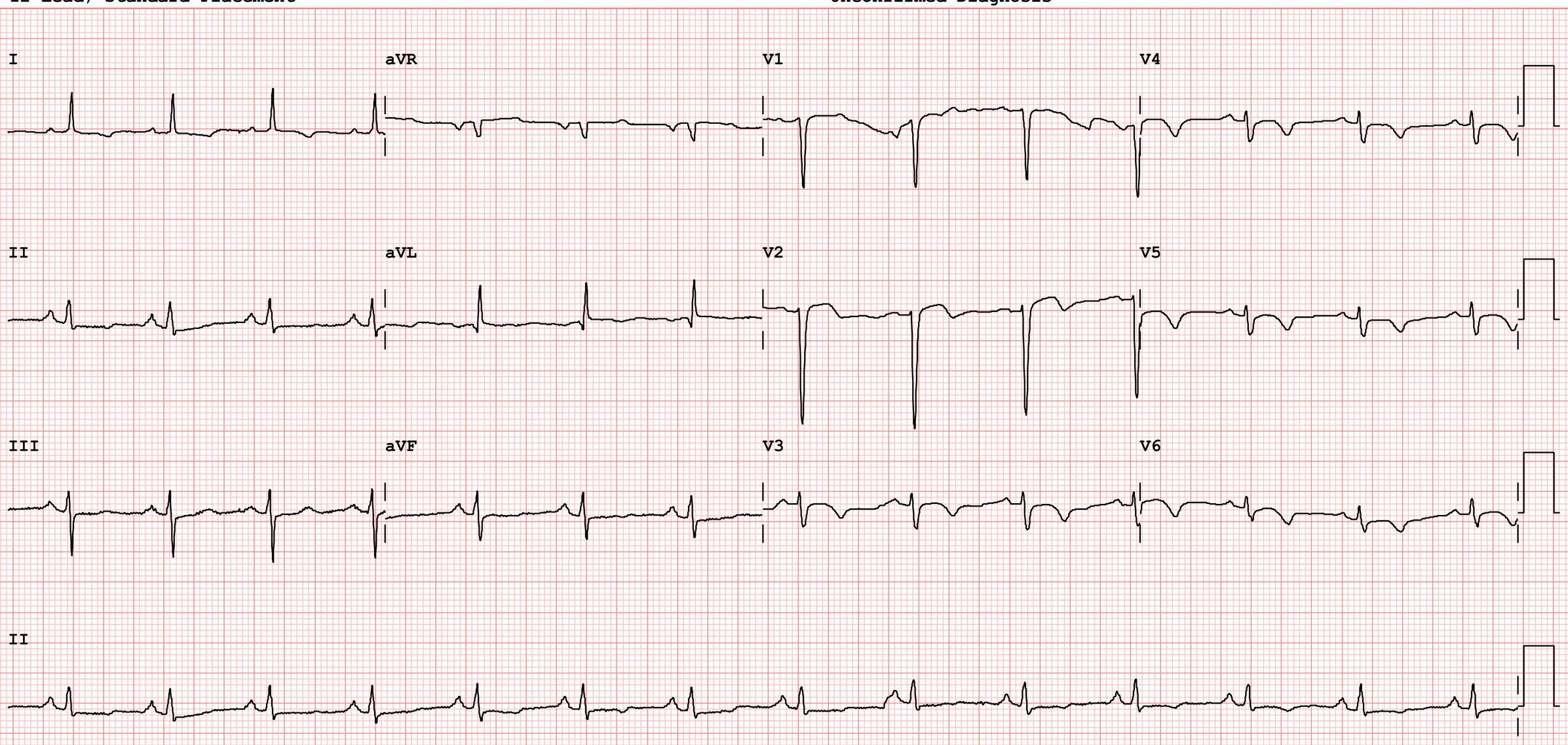
PAMULAPARTHI VENKATA HARI HARA RAO 10/09/2024 10:23:23

62 Years Male SRINIVASA HEART CENTRE,HNK,WGL.

Rate	84	. SINUS RHYTHM	normal P axis, V-rate 50- 99
RR	714	. ABNORMAL R-WAVE PROGRESSION, LATE TRANSITION	QRS area<0 in V5/V6
PR	159	. ABNRM T, CONSIDER ISCHEMIA, ANTEROLATERAL LDS	T <-0.20mV, I aVL V2-V6
QRSD	83		
QT	352		
QTcB	417		
QTcF	394		
--AXIS--			
P	71		
QRS	9		
T	159		

- ABNORMAL ECG -

12 Lead; Standard Placement Unconfirmed Diagnosis



Device: Speed: 25 mm/sec Limb: 10 mm/mV Chest: 10.0 mm/mV F 60~ 0.15-150 Hz 100B CL P?